# CASO CLÍNICO/CLINICAL CASE

# Criptococose Pulmonar num doente imunocompetente.

Revisão do tema a propósito de um caso clínico

Pulmonary cryptococcosis in a immunocompetent patient. A case report and a review

IAM LAP FONG\*, CARLOS GLORIA\*\*, ISABEL MESQUITA\*\*, NELSON DIOGO\*\*\*

Serviço de Pneumologia do Centro Hospitalar Conde S. Januário em Macau. Responsável do Serviço: Dr. Nelson Diogo

#### RESUMO

A Criptococose é uma infecção relativamente rara causada por um fungo, o Criptococcus neoformans, que se encontra largamente distribuido por todo o mundo. Após a sua inalação as manifestações clínicas variam desde uma simples colonização pulmonar até uma infecção disseminada e invasiva. A maioria dos casos ocorre em doentes imunodeprimidos sendo a meningoencefalite a principal manifestação da criptococose.

## ABSTRACT

Cryptococcosis is a relatively rare infection, caused by the yeast-like fungus Cryptococcus neoformans, an organism with a worldwide distribution. After the inhalation of Cryptococcus neoformans the clinical manifestations range from pulmonary colonization to disseminated invasive fungal infection. Most cases occur in immunocompromised patients and meningoencephalitis is the most common manifestation of cryptococcosis.

Recebido para publicação: 99.05.25 Aceite para publicação: 99.07.09

Interno do Internato Complementar de Pneumologia do Centro Hospitalar Conde S. Januário

<sup>\*\*</sup> Assistente Hospitalar Graduado de Pneumologia do Centro Hospitalar Conde S. Januário

<sup>\*\*\*</sup> Assistente Hospitalar Graduado de Pneumologia do Centro Hospitalar Conde S. Januario e Responsável do Serviço de Pneumologia do CHCSJ

Os autores apresentam um caso de criptococose pulmonar num doente jovem e imunocompetente.

REV PORT PNEUMOL 1999; V (4): 419-426

Palavras-chave: Criptococose; micose pulmonar; punção aspirativa transtorácica.

We describe one case of pulmonary cryptococcosis in an immunocompetent young male patient.

REV PORT PNEUMOL 1999; V (4): 419-426

**Key-words:** Criptococosis; pulmonary mycosis; percutaneous fine needle aspiration

#### INTRODUCTION

Cryptococcosis is a rare chronic, subacute to acute infection that causes three major forms of disease: central nervous system (CNS), pulmonary, and disseminated infection. A truly cosmopolitan fungus, Cryptococcus neoformans, recognized to cause human infection on all five continents causes this disease. In contrast to other fungal diseases such as histoplasmosis and coccidioidomycosis, which are endemic in well-defined regions, cryptococcosis is ubiquitous.

Cryptococus neoformans, an encapsulated yeast, with variable size and shape (round to oval) (1) was originally described as a human pathogen in 1894, as cited by Cameron and Perfect (2) and is classically associated with desiccated pigeon feces, although the organism can be found in the feces (3) of other birds including turkeys and starlings as well as in bat feces. Soil often contains Cryptococcus, especially if is contaminated with bird droppings.

Cryptococcosis is acquired by inhaling aerosols containing the yeast; it rarely occurs as a consequence of direct inoculation. Cryptococcus does not appear to spread directly from person to person (4). Once in the alveoli, propagation of the yeast begins by binary fission, and the organism reacquires its characteristically large polysaccharide capsule. Cryptococcus is unique among the pathogenic fungi in expressing an extensive polysaccharide capsule, which is primary determinant of virulence in vivo (5). This capsule is strongly antiphagocytic, and its presence inhibits

chemotaxis. In many healthy individuals, there is a little cellular response, and the organism grows as a mass of gelatinous material; in others, abundant granuloma formation occurs, and the number of organism is small. The fungus produces no toxins, and there is very little tissue destruction.

Although yeast can be isolated from the respiratory tract of immunocompetent hosts, *C. neoformans* is not considered normal respiratory flora in either humans or animals (6).

Primary infection with Cryptococcus neoformans usually follows inhalation of the fungus with infection of the lungs. A transient colonization of the tracheobronchial tree may result, or more extensive pulmonary involvement may develop. Cryptococcal infection results in self-limited pulmonary disease in most healthy persons. Occasionally, isolated pulmonary cryptococcosis is diagnosed (7). The final result of pulmonary cryptococcal infection may be a cryptococcoma or a residual pulmonary nodule (8).

After some time in the lungs, the organism hematogenously spreads to extrapulmonary tissues; since it has a predilection for the CNS, infected persons usually contract meningoencephalitis (9), which is the most commonly recognized manifestation of cryptococcosis and the most common cause of death from cryptococcal infection (10). The prostate, kidneys, lymph nodes, bone and skin may be involved in disseminated cryptococcosis, in fewer than 25% of cases.

This article reports the case of an immunocompetent patient that presented a mass on chest radiograph, strongly suspicious to be malignant.

#### CASE REPORT

A 38 year-old Chinese smoker (20 pack-years) male was sent in June 1996 to the outpatient Department of Pulmonology of Centro Hospitalar Conde S. Januário because had an abnormal chest radiograph. He had experienced dry cough and recurrent frontal pulse-like headache with dizziness since March 1996. He also reported a right chest pain for few days and a 3-4 kg weight loss. He denied dyspnea, hemoptysis, fever, chills and night sweats. He had no history of alcohol or drug use, HIV risk factors and had no known contact with an active tuberculosis patient. Social history was noncontributory.

Several practitioners prescribed him a non-steroid anti-inflammatory that relieved the headache. After a chest radiograph, that showed an abnormal image, he was referred to our hospital.

He had been employed as a blacksmith during several years.

On physical examination his temperature, pulse, and respiratory rate were within normal ranges. Lung auscultation revealed slight decrease of breath sounds at the right posterior lower lung field. No lymphadenopathy was palpable and the neurologic examination showed no alterations.

Laboratory studies were normal, except mild leukocytosis (13.300 cells/mm3 with 72% neutrophils), and increased erythrocyte sedimentation rate (81 mm/h). The HIV1 and 2 serologic tests were negatives.

The chest radiograph showed a well-demarcated mass in the right lower lobe with occlusion of the right costo-diaphragmatic angle. There was no hilar or mediastinal adenopathy (Fig. 1).

Computed tomography (CT) of the chest (Fig.2) showed a 5x 6-cm mass of heterogeneous density in the right lower lobe. A CT scan of abdomen and brain did not disclose any abnormalities.

The examination with a bronchofiberscope revealed slight redness of the mucous on posterior basal segment of right lower lobe bronchus. The biopsy specimen of the mucous demonstrated inflammatory

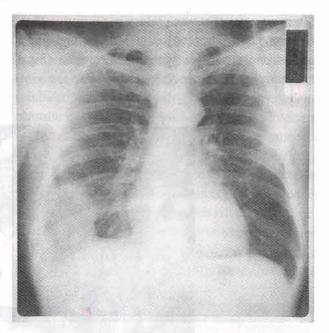

Fig. 1 - Posteroanterior chest radiograph

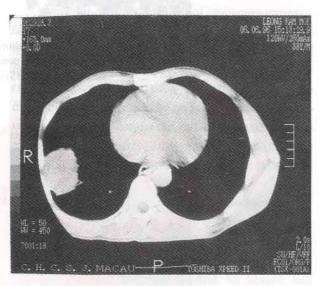

Fig. 2 - CT scan of the chest

signs. All cultures of the lavage fluid were negative and cytological examination of the lavage cell showed no evidence of malignancy.

A percutaneous fine-needle aspiration was performed under fluoroscopic, and three specimens were obtained which showed an oval-shaped yeast, with

Julho/Agosto 1999

50µm diameter, that was uniformly positive with the Grocott methenamine silver (GMS) method (Fig.3) and strongly positive with mucincarmine (Fig.4) suggestive of *Cryptococcus neoformans*.

The patient was treated with amphotericin B (0,3 mg/kg/day), and 5-flucytosine (100mg/kg/day) over 6 weeks. He was switched to oral fluconazol (400mg daily) for three more weeks. The dimensions of the

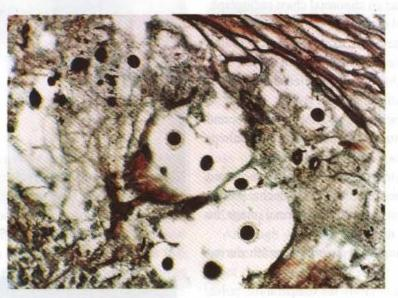

Fig. 3 – Fine-needle aspiration showing an oval-shaped yeast, that was uniformly positive with Grocott's methenamine silver nitrates (GMS) method staining

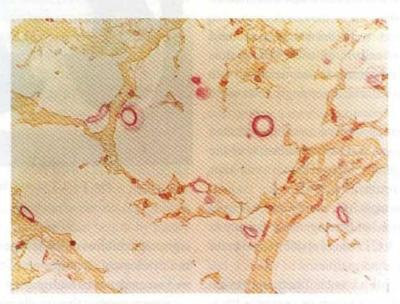

Fig. 4 – Mucicarmine stain showing densely staining cell wall and almost perfectly round shape, characteristic of Cryptococcus neoformans

mass markedly decreased (Fig. 5) but the patient underwent excision of the mass because medical treatment could not completely eradicate the infection.

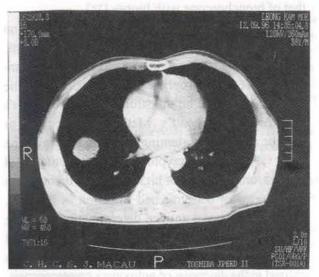

Fig. 5 - CT scan of the chest after antifungal therapy

### DISCUSSION

A rare disease before the HIV epidemic, cryptococcosis was identified very early in the epidemic as one of the most common life-threatening infections in AIDS patient's (11).

Although the prevalence of *C. neoformans* in pulmonary specimens is rare, the significance will depend mostly on the immune status of the host, the virulence of the *C. neoformans*, and the size of the inoculum (12). The main morbidity in cryptococcal infection comes from the dissemination of the fungus beyond the confines of the lung.

C. neoformans is strongly tropic for the CNS, and the vast majority of clinically recognized infections involve the meninges.

Cryptococcal infection can affect people with intact immune system, although it is diagnosed most often in persons with underlying immune defect (13). Cryptococcus causes disease in immunocompromised hosts as well in apparently immunocompetent (14,15) like this case illustrates.

The predisposing conditions reflect the fact that T--cell-mediated immunity is the most important mechanism of defense against Cryptococcus (16). Once a certain amount of Cryptococcus neoformans is inhaled it will form a polysaccharide capsule. The capsular polysaccharide has been shown to interfere with the attachment of phagocytic cells to cryptococci and will induce T-cell suppression of both the cell--mediated and antibody response to the organism. In most individuals, the symptoms are self-limited as polymorphonuclear leukocytes can kill the cryptococci before they capsulate. In the immunocompromised individuals, the organism in the lung will cause a mild inflammatory response. In this patient we do not found any predisposing factors to the cryptococcal infection.

Approximately 80 to 90% of cases of cryptococcosis are identified in hosts with advanced HIV infection (17,18).

Other well-described causes of immunosuppression include long-standing immunosupressive treatment regimens, organ transplantation, Hodgkin's and non-Hodgkin's lymphoma, leukemia, diabetes *mellitus*, and liver disease such as cirrhosis (12). The infection there appears to be no race-related predilection but has been diagnosed in two to three times as many males as females and typically occurs in adults (4). The fungus demonstrates no endemic pattern of distribution (19).

Temperate climates are the primary location for this encapsulates fungus that is believed to lead to cryptococcosis following inhalation of the organism (20). Pulmonary infection can be asymptomatic and subclinical, mild and self-limited, or severe and progressive (4). The majority of patients with clinical symptoms are immunocompromised (2.4). In immunocompetent patients, cryptococcal infections usually are limited to the lung; disseminated disease is rare (2.4). Primary pulmonary cryptococcosis was first reviewed by Campbell in 1996 (21). In this case series, only 20% had positive sputum culture. Approximately one-third of hosts are asymptomatic, while the other two-thirds present with symptoms such as

cough, chest pain, sputum production, fever, weight loss, and hemoptysis.

In another series (22) individuals nonimmunocompromised with the pulmonary form developed symptoms in about one-half of the cases while the remaining patients were discovered to have cryptococcosis only after evaluation of an abnormality discovered on routine chest radiographic examination. Cough, mild sputum production, and low-grade fever may be the only manifestation of initial exposure to *C. neoformans*.

In contrast to nonimmunocompromised patients, most patients with AIDS and pulmonary cryptococcosis have symptoms of fever and cough (23). Immunos-supressed patients with pulmonary cryptococcosis commonly (in about 80% of cases) develop meningoencephalitis (7).

Radiographic manifestations of pulmonary infection ranges widely and depend on both the immune status and type of C. neoformans. Well-defined nodular (single or multiple) infiltrates or well-defined patchy infiltrates are commonly seen in the normal host (22). Diffuse pulmonary disease associated with diffuse interstitial infiltrates, or widespread alveolar consolidation is more commonly seen in AIDS patients or in those who are severely immunodeficient (24,25). Mass lesions, as seen in our patient, are not uncommon and may resemble malignancy. Pleural effusion is rare. Cavitation is uncommon, and mediastinal adenopathy, pleural effusion, and calcification are rare. Empyema, pneumothorax and pleural involvement suggesting a Pancoast's tumor have been reported (26,27,28). Miliary pattern in a patient with the AIDS was described by Douketis (29).

Diagnosis of cryptococcal pulmonary infection requires isolation of the organism from pulmonary secretions or tissues or visualization in histopathologic specimen (30). Sputum cultures are unreliable for establishing the diagnosis because *C. neoformans* can colonize the upper airway of uninfected patients, and cultures may be negative even with an active infection (3). The diagnosis by fine needle aspiration,

has been previously described (31), may be necessary to confirm the diagnosis of pulmonary infection. The diagnostic yield of fine needle aspiration, in cases like our patient, has been shown to be higher than that of bronchoscope with biopsy (32).

Cryptococci may be difficult to visualize on routine hematoxylin-and-eosin-stained sections, although identification of the organism can be enhanced by use of appropriate special stain (30). The diagnosis is based on the strongly positive Mayer's mucicarmine, Grocott's Methenamine Silver or Perodic acid-Schiff staining of the organism in the tissue (33). Increased cryptococcal antigen titers (1:8 or more) are indicative of high burden of organism in the lung or of disseminated infection or both (2). Direct cryptococcal antigen determinations on lung aspirates (34), brochoalveolar fluid (35), pleural effusion (36), serum (37), have also previously been utilized in the diagnosis of pulmonary cryptococcosis. In a recent review (38) Aberg and colleagues concluded that in the majority of the patients with pulmonary cryptococcosis who are not HIV-infected, the lung appeared to be the sole organ involved, and a workup for systemic infection was rarely helpful.

As the treatment of pulmonary cryptococcosis has not been the subject of extensive study, recommendations regarding therapy for this form of cryptococcal infection must be inferred from treatment regimens used for meningitis (30). Patz et al (39) and Kerkring (40) suggest that isolated pulmonary infections in immunocompetent patients does not require antifungal therapy. Amphotericin B and Flucytosine for at least 6 weeks have been considered standard for patients without HIV infection. Beyond medical management surgical treatment is considered in those patients with localized disease (41) and/or has no response to medical treatment.

#### ACNOWLEDGEMENTS

The authors are grateful to Daniel Piscarreta for histology photography.

#### REFERENCES

- LARONE DH. Medically Important Fungi: A Guide to Identification. 3 rd ed. American Society of Microbiology, Washington DC.
- CAMERON ML, PERFECT JR. Pulmonary cryptococcosis: pathophysiological and clinical characteristics. In: Chmel E, ed. Pulmonary infectious and Immunity. New York: Plenum Press 1994; 249.
- KONEMAN et al. Color Atlas and Textbook of Diagnostic Microbiology. 4<sup>th</sup> Edition. JB Lippincott Company, Philadelphia.
- BOYARS MC, ZWISCHENBERGER JB, COX CS. Clinical manifestations of pulmonary fungal infection. J Thoracic Imaging 1992; 7: 12-22.
- DEEPE G S, BULLOCK W E. Immunological aspects of fungal pathogenesis. European Journal of Clinical Microbiology and Infectious Disease 1990; 9: 377-380.
- DUPERVAL R, HERMANS PE, BREWER NS et al. Cryptococcosis, with emphasis on the significance of isolation of Cryptococcus neoformans from respiratory tract. Chest 1977; 72: 13-19.
- KERKERING TM, DURMA RJ, SHADOMY S. The evolution of pulmonary cryptococcosis. Ann Intern Med 1981; 94: 611-616.
- DAIL D, HAMMAR S. Pulmonary Pathology. 2<sup>nd</sup> Edition. Springer – Verlag, New York.
- KWON-CHUNG KJ. Cryptococcosis. In: Kwon-Chung KJ, Bennet JE, editors. Medical mycology Philadelphia: Lea & Febiger. 1992; 397-446.
- MURRAY et al. Manual of Clinical Microbiology. 6th edition. American Society of Microbiology Press. Washington DC.
- DISMUKES WE. Cryptococcal meningitis in patients with AIDS, J Infec Dis 1988; 157: 624-8.
- MUNDY LM, POWDERLY WG. Invasive fungal infections: Cryptococcosis. Semin Resp Care Med 1997; 18: 249-257.
- GOLDMAN M, WHEAT LJ. Cryptococcal infections. In: Fishman's Pulmonary Diseases and Disorders, 3<sup>rd</sup> edition, 1998; 2305-2312. McGraw-Hill Companies, inc.
- KWON-CHUNG KJ. Cryptococcosis. In: Kwon-Chung KJ, Bennet JE, editors. Medical mycology. Philadelphia: Lea & Febiger 1992; 397-446.
- MITCHELL TG, PERFECT JR. Cryptococcosis in the era of AIDS – 100 years after the discover of C. neoformans. Cli Microbiol Rev 1995; 8: 515-48.
- 16. HUFFNAGLE GB, YATES JL, LIPSCOMB MF: Immu-

- nity to a pulmonary *Cryptococcus neoformans* infection requires both CD4+ and CD8+ T cells. J Exp Med 1991; 173: 793-800.
- DIAMOND RD. Principles and Practice of Infectious Diseases, 1995; 4th edn. Mandell GL, Bennett JE, and Dolin R eds, 2232-2340. Churchill Livingstone.
- DROMER F, MATHOULIN S, DUPONT B, LAPORTE A, and the FRENCH RYPTOCOCCOSIS STUDY GROUP. Epidemiology of cryptococcosis in France: A 9-year survey (1985-1993). Clin Infect Dis 1996; 23: 82-90.
- LEVITZ SM. The ecology of C. neoformans and the epidemiology of cryptococcosis. Rev Infect Dis 1991; 13: 1163-1169.
- ELLIS DH, PFEIFFER TJ. Ecology, life cycle, and infectious propagate of *Cryptococcus neoformans*. Lancet 1990; 336: 923-25.
- CAMPBELL GD. Primary pulmonary cryptococcosis. Am Rev Respir Dis 1966; 94: 236-43.
- ROZENBAUM R, GONÇALVES AJR. Clinical epidemiology study of 171 cases of cryptococcosis. Clin Infect Dis 1994; 18: 369-380.
- MEYOHAS MC, ROUX P, BOLLENS D et al. Pulmonary cryptococcosis: Localized and disseminated infections in 27 patients with AIDS. Clin Infect Dis. 1995; 21: 628-633.
- FRIEDMAN EP, MILLER RF, SEVERN A et al. Cryptococcal pneumonia in patients with acquired immunodeficiency syndrome. Clin Radiol 1995; 50: 756-760.
- PERLA EN, MAAYAN S, MILLER SN et al. Disseminated cryptococcosis presenting as the adult respiratory distress syndrome. NY State J Med 1985; 85: 704-706.
- MULANOVICH VE, DISMUKES WE, MARKOWITZ N. Cryptococcal empyema: case report and review. Clin Infect Dis 1995; 20: 1396-1398.
- SIGNS DJ, WAGNER DS. Pulmonary Cryptococcus presenting as Pneumothorax in a patient with AIDS. Clin Infect Dis 1995; 21: 1524-1525.
- MITCHELL DH, SORRELL TC. Pancoast's syndrome due to pulmonary Infection with Cryptococcus neoformans variety gattii. Clin Infect Dis 1992; 14: 1142-1144.
- DOUKETIS JD, KESTEN S. Miliary pulmonary cryptococcosis in a patient with the acquired immunodeficiency syndrome. Thorax, 48:402-3.
- GOLDMAN M, WHEAT LJ. Cryptococcal infections. Fishman's Pulmonary Diseases and Disorders, 3<sup>rd</sup> edition, 1998; 2305-2312. McGraw-Hill Companies, Inc.

- WATTS AE. Localized pulmonary cryptococcosis: diagnosis by fine needle aspiration. Acta Cyto 1983; 27: 457-59.
- SILVERMAN JF, JOHNRUDE IS. Fine needle aspiration cytology of granulomatous cryptococcosis of the lung. Acta Cyto 1985; 29: 157-61.
- KWON-CHUNG KJ, BENNET JE. Medical Mycology, Philadelphia, Lea & Febiger 1992.
- LIAW YS, YANG PC, YU CJ, CHANG DB, WANG HJ, LEE LN, KUO SH, LUH KT. Direct determination of cryptococcal antigen in transthoracic needle aspirate for diagnosis of pulmonary cryptococcosis. J Clin Microbiol 1995; 33: 1588-91.
- BAUGHMAN RP, RHODES JC, DOHN MN, HENDER-SON H, FRAME PT. Detection of cryptococcal antigen in bronchoalveolar lavage fluid: a prospective study diagnostic utility. Am Rev Respir Dis 1992; 145: 1226-29.
- YOUNG EJ, HIRSH DD, FAINSTEIN V, WILLIAMS TW. Pleural effusions due to Cryptococcus neoformans: a review of

- the literature and report of two cases with cryptococcal antigen determinations. Am Rev Respir Dis 1980; 121: 743-47.
- JENSEN WA, ROSE RM, HAMMER SM, KARCHMER AW. Serologic diagnosis of focal pneumonia caused by Cryptococcus neoformans. Am Rev Respir Dis 1985; 132: 189-91.
- ABERG JA, MUNDY LM, POWDERLY WG. Pulmonary cryptococcosis in Patients without HIV Infection. Chest 1999, 115: 734-740.
- PATZ EF, GOODMAN PC. Pulmonary cryptococcosis. J Thoracic Imaging 1992; 7: 51-5.
- KERKERING TM, DUMA RJ, SHADOMY S. The evolution of pulmonary cryptococcosis: clinical implications from a study of 41 patients with and without compromising host factors. Annals of Internal Medicine, 1981, 94: 611-6.
- SMITH FS, GIBSON P, NICHOLLS TT, SIMPSON JA. Pulmonary resection localized lesions of cryptococcosis (torulosis) a review of eight cases. Thorax 1976; 31: 121-126.