## References

- Young T, Palta M, Dempsey J, Skatrud J, Weber S, Badr S. The occurrence of sleep-disordered breathing among middleaged adults. N Engl J Med. 1993;328:1230–5, http://dx.doi.org/ 10.1056/NEJM199304293281704.
- Bixler EO, Vgontzas AN, Lin HM, Ten Have T, Rein J, Vela-Bueno A, et al. Prevalence of sleep-disordered breathing in women: effects of gender. Am J Respir Crit Care Med. 2001;163 3 Pt 1:608–13, http://dx.doi.org/10.1164/ajrccm.163.3.9911064.
- Dancey DR, Hanly PJ, Soong C, Lee B, Hoffstein V. Impact of menopause on the prevalence and severity of sleep apnea. Chest. 2001;120:151–5. Available at: http://www.ncbi.nlm.nih.gov/ pubmed/11451831 [accessed 13.01.14].
- Young T, Finn L, Austin D, Peterson A. Menopausal status and sleep-disordered breathing in the Wisconsin Sleep Cohort Study. Am J Respir Crit Care Med. 2003;167:1181–5, http://dx.doi.org/10.1164/rccm.200209-10550C.

CrossMark

 Manber R, Kuo TF, Cataldo N, Colrain IM. The effects of hormone replacement therapy on sleep-disordered breathing in postmenopausal women: a pilot study. Sleep. 2003;26:163–8. Available at: http://www.ncbi.nlm.nih.gov/pubmed/12683475 [accessed 13.01.14].

A. Tavares e Castro\*, J.C. Duarte, J. Cravo, S. Freitas, M.J. Matos

Pulmonology Unit, Hospitais da Universidade de Coimbra, Centro Hospitalar e Universitário de Coimbra, Coimbra, Portugal

\* Corresponding author. *E-mail address*: anatavaresecastro@gmail.com (A. Tavares e Castro).

# Diagnosis of pulmonary sequestration using imaging methods

# Diagnóstico de sequestro pulmonar usando métodos de imagiologia

#### Dear Editor:

Pulmonary sequestration (PS) is a rare congenital malformation. Several reports describe preoperative diagnostic difficulties with this pathology.<sup>1-3</sup> The authors report a case of intralobar sequestration (IS) and intend to draw attention to the importance of imaging modalities, including Computed Tomography (CT) with contrast for the diagnosis, in order to reduce the number of patients sent for surgery without an accurate diagnosis.

IS corresponds to 75–90% of all sequestrations consisting of non-functioning lung tissue that falls within the normal lung parenchyma without its own visceral pleura; it is usually unrelated to the tracheobronchial tree. It is irrigated by an abnormal systemic artery derived mainly from the aorta. About 20% of cases are irrigated by more than one artery.<sup>1–3</sup>

IS presents frequently in adolescents and young adults, but rarely in adults over 40 years, with recurrent infection and hemoptysis; 15% of patients are asymptomatic.<sup>1,2</sup>

The diagnosis is suggested by the identification of the abnormal blood vasculature in imaging studies. The average rate of reported preoperative misdiagnosis in the literature is high. Angiography used to be considered the method of choice for preoperative diagnosis, has been replaced by non-invasive methods. Conventional CT does not consistently show anomalous arterial supply. Thus, CT with contrast has emerged as the imaging test of choice.<sup>1–5</sup>

Surgical resection is the treatment of choice.<sup>1,2</sup>

*Case report*: Female patient, Caucasian, 64 years old, house cleaner, no smoking or alcohol habits. Referred for pulmonology evaluation because she had asthenia and adynamia with one-year evolution, weight loss (13 kg in six months), a CT showing fibrosis areas, traction bronchiectasis and an encysted and loculated left pleural effusion.

In relation to antecedents, the key was anaemia of unknown cause and an episode of respiratory infection which dragged on (one year ago). She did not report any hemoptysis episodes.

A thoracic CT with contrast was performed and showed a vascular image in the internal basal segment of the left lower lobe,  $47 \text{ mm} \times 47 \text{ mm}$ , with at least two arteries originating from the lower thoracic aorta; this was suggestive of PS. There were also fibrosis areas and bronchiectasis (Fig. 1).

A left lower lobectomy was performed and the anomalous arteries were joined up. An anatomopathological examination showed a cavitary formation of 5 cm, with apparent communication with the bronchial tree and pulmonary condensation of the surrounding parenchyma. Microscopically, this was a cystic lesion lined with respiratory epithelium; adjacent to this, there were many dilated and mucous retention airspaces, tortuous blood vessels and wall thickening, which are consistent with IS.

A diagnostic hypothesis suggested from the first CT (without contrast) was encysted pleural effusion. The performance of CT with contrast was central to the correct diagnosis of preoperative PS.

In this case, the highlights are the unusual age of onset of clinical presentation, nonspecific and uncharacteristic symptomatology, PS irrigated by two arteries and communication with the tracheobronchial tree.

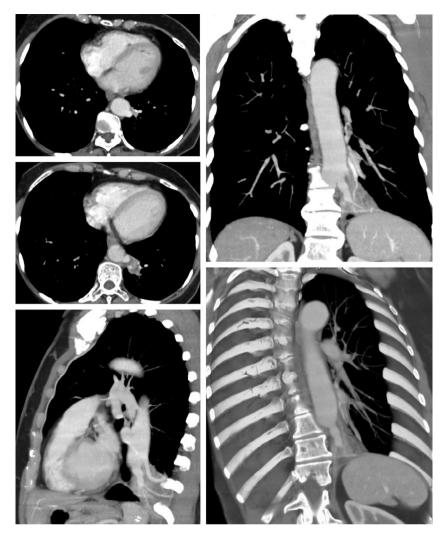

**Figure 1** Thoracic CT with contrast: vascularized image consistent with pulmonary sequestration in the internal basal segment of the left lower lobe, extending to the posterior basal, with at least two large arteries originating from the inferior thoracic aorta.

## References

- Vieira J, Rego A, Oliveira A, Sa Ferreira D, Furtado A, Couceiro A, et al. Bronchopulmonary sequestration – a 12-year experience. Rev Port Pneumol. 2006;12:489–501 [Epub: 2006/11/23].
- Abbey P, Das CJ, Pangtey GS, Seith A, Dutta R, Kumar A. Imaging in bronchopulmonary sequestration. J Med Imaging Radiat Oncol. 2009;53:22-31 [Epub: 2009/05/21].
- 3. Wei Y, Li F. Pulmonary sequestration: a retrospective analysis of 2625 cases in China. Eur J Cardiothorac Surg. 2011;40:e39-42 [Epub: 2011/04/05].
- Pugliese JG, Bartholo TP, Santos HT, Saito EH, Costa CH, Rufino R. Usefulness of chest CT in the diagnosis of pulmonary sequestration [A utilidade da TC de torax no diagnostico do sequestro pulmonar]. J Bras Pneumol. 2010;36:260-4 [Epub: 2010/05/21].
- 5. Yue SW, Guo H, Zhang YG, Gao JB, Ma XX, Ding PX. The clinical value of computer tomographic angiography for

the diagnosis and therapeutic planning of patients with pulmonary sequestration. Eur J Cardiothorac Surg. 2013;43: 946–51 [Epub: 2012/09/08].

Rita Gomes<sup>a,c,\*</sup>, Filomena Luís<sup>b,c</sup>, Madalena Reis<sup>a</sup>

 <sup>a</sup> Pulmonology Resident, Pulmonology Department at Sousa Martins Hospital, Local Health Unit, Guarda, Portugal
<sup>b</sup> Pulmonology Assistant, Pulmonology Department at Sousa Martins Hospital, Local Health Unit, Guarda, Portugal
<sup>c</sup> Faculty of Health Sciences of the University of Beira Interior, Portugal

\* Corresponding author. *E-mail addresses*: gomes.rita.dm@gmail.com, ritad\_gomes@hotmail.com (R. Gomes).