

Figure 1 (a) Thoracoscopy shows cluster of cysts in the left superior lobe and (b) chest-CT shows multiple lung cysts with various size and irregular shape.

This is to our knowledge the second reported case of BHDS in Portugal. Our aim is to alert to its existence in order to allow for early detection and prevention of the more serious complications, such as renal cancer, both in presenting patients and in relatives at-risk.

Conflicts of interest

The authors have no conflicts of interest to declare.

References

1. Menko FH, van Steensel MA, Giraud S, Friis-Hansen L, Richard S, Ungari S, et al. Birt–Hogg–Dubé syndrome: diagnosis and management. *Lancet Oncol.* 2009;10(12):1199–206.
2. Schmidt LS, Linehan WM. Clinical features, genetics and potential therapeutic approaches for Birt–Hogg–Dubé syndrome. *Expert Opin Orphan Drugs.* 2015;3(1):15–29. <http://dx.doi.org/10.1517/21678707.2014.987124>.
3. Dal Sasso AA, Belém LC, Zanetti G, Souza CA, Escuissato DL, Irion KL, et al. Birt–Hogg–Dubé syndrome. State-of-the-art review with emphasis on pulmonary involvement. *Respir Med.* 2015;109(3):289–96.
4. Lencastre A, Ponte P, Apetato M, Nunes L, Lestre S. Síndrome de Birt-Hogg-Dubé. *Anais Brasileiros de Dermatologia.* 2013;88 6 (Suppl. 1):203–5. Available from: <http://www.scielo.br/scielo.php?script=sci.arttext&pid=S0365-05962013000800203&lng=en&tlng=pt.10.1590/abd1806-4841.20132199> [retrieved 03.09.15].
5. Khoo SK, Bradley M, Wong FK, Hedblad MA, Nordenskjöld M, Teh BT. Birt–Hogg–Dubé syndrome: mapping of a novel hereditary neoplasia gene to chromosome 17p12-q11.2. *Oncogene.* 2001;20(37):5239–42.
6. Gupta N, Seyama K, McCormack FX. Pulmonary manifestations of Birt–Hogg–Dubé syndrome. *Fam Cancer.* 2013;12(3):387–96. Available from: <http://www.pubmedcentral.nih.gov/articlerender.fcgi?artid=4409425&tool=pmcentrez&rendertype=Abstract> [cited 16.05.15].
7. Johannesma PC, Reinhard R, Kon Y, Sriram JD, Smit HJ, van Moorselaar RJ, et al. Prevalence of Birt–Hogg–Dubé syndrome in patients with apparently primary spontaneous pneumothorax. *Eur Respir J.* 2015;45(4):1191–4.

L. Martins^{a,*}, M. Caixeiro^b, C. Costa^a, S. Feijó^a, C. Bárbara^a

^a Department of Pulmonary Medicine, Centro Hospitalar Lisboa Norte, Lisboa, Portugal

^b Department of Infectious Diseases, Hospital Prof. Doutor Fernando Fonseca, Amadora, Portugal

* Corresponding author.

E-mail address: lfpm84@gmail.com (L. Martins).

Available online 14 May 2016

<http://dx.doi.org/10.1016/j.rppnen.2016.04.002>
2173-5115/

© 2016 Sociedade Portuguesa de Pneumologia. Published by Elsevier España, S.L.U. This is an open access article under the CC BY-NC-ND license (<http://creativecommons.org/licenses/by-nc-nd/4.0/>).

Textiloma: A forgotten diagnosis



To the Editor,

The term “textiloma” (also “gossypiboma”) describes a sponge or other retained surgical material and the surrounding foreign body reaction. The most frequent sites of intrathoracic textiloma are the pleural and pericardial cavities. Textilomas are essentially inert and lead to aseptic foreign body reactions with fibroblastic reactions and encapsulation. This rare iatrogenic complication of surgery

can have severe medical consequences, such as infection or formation of abscesses. Because of its rarity, the diagnosis of textiloma is easily overlooked, particularly when the clinical presentation is delayed. Some patients remain clinically asymptomatic for many years, and then present clinical signs. The most common clinical manifestations are chest pain and cough.^{1–5}

A 56 year-old man was admitted with cough and chest pain. The patient had undergone myocardial revascularization 6 months previously. A chest radiograph showed opacity in the lower left hemithorax. All laboratory tests

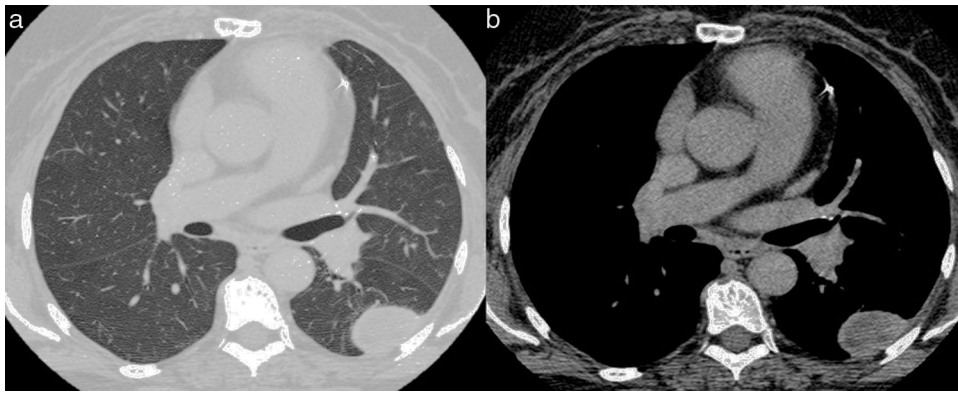

Figure 1 Axial chest computed tomography images obtained with the pulmonary (a) and mediastinal (b) window settings reveal a well-defined mass of probable extrapulmonary origin (the larger diameter is related to the pleural surface, and the mass, in its anterior portion, forms an obtuse angle with the chest wall), located posteriorly in the middle third of the left hemithorax, in close contact with the pleural surface.

were normal. A chest computed tomography demonstrated a posterior well-defined mass in the middle third of the left hemithorax, in close contact with the pleural surface (Fig. 1). Surgical exploration revealed well-encapsulated surgical gauze in the left hemithorax.

Computed tomography (CT) is the most effective method for detecting a retained intrathoracic textiloma. Thoracic textilomas most commonly present on CT as masses with regular contours and well-defined borders, demonstrating peripheral enhancement with the use of intravenous contrast material. The inner region frequently shows heterogeneous density and findings consistent with gas, calcification, sponge-like material, or a radiopaque marker.²⁻⁵ Gas may be present in the sponge mesh, resulting in a whorl-like pattern.⁴ However, a surgical sponge left in the pleural space does not typically result in images of gas because of the reabsorption of air by the pleura, which usually occurs within the first 30 days after surgery.² Later, atypical calcification and the thick, irregular inflammatory wall of the mass may mimic a chronic infectious or granulomatous process or neoplasm. The inner region may present a folded or spongiform pattern, with or without air bubbles.^{2,3} In the early postoperative period, such radiological findings may be confused with abscess formation and complicated hematoma or seroma. The mass may also contain wavy, striped, high-density areas that represent the sponge itself, with a typical whorl-like appearance corresponding to the sponge fibers.^{2,4} The incorporation of radiopaque markers in swabs can significantly aid the radiological detection of a retained swab.^{2,5} When a radiopaque filament is present, the correct diagnosis may be established by plain radiography.⁴

In conclusion, textiloma is a rare complication of thoracic surgery. Because of its non-specific clinical and radiographic presentations, the diagnosis of intrathoracic textiloma may be easily overlooked. Early recognition and prompt treatment will reduce the sequelae of this undesirable condition. Thus, textiloma should be included in the differential diagnosis of an intrathoracic mass, in addition to hematoma

and abscess formation, in any patient who has undergone thoracotomy.

Conflicts of interest

The authors have no conflicts of interest to declare.

References

1. Suut S, Al-Ani Z, Allen C, Rajiah P, Durr-E-Sabih, Al-Harbi A, et al. Pictorial essay of radiological features of benign intrathoracic masses. *Ann Thorac Med.* 2015;10:231–42.
2. Machado DM, Zanetti G, Araujo Neto CA, Nobre LF, Meirelles GS, Silva JL, et al. Thoracic textilomas: CT findings. *J Bras Pneumol.* 2014;40:535–42.
3. Suwatanapongched T, Boonkasem S, Sathianpitayakul E, Leelachaikul P. Intrathoracic gossypiboma: radiographic and CT findings. *Br J Radiol.* 2005;78:851–3.
4. Coşkun M, Boyvat F, Ağildere AM. CT features of a pericardial gossypiboma. *Eur Radiol.* 1999;9:728–30.
5. Sheehan RE, Sheppard MN, Hansell DM. Retained intrathoracic surgical swab: CT appearances. *J Thorac Imaging.* 2000;15:61–4.

E. Marchiori^{a,*}, L.F. Nobre^b, G. Zanetti^a

^a *Federal University of Rio de Janeiro, Rua Professor Rodolpho Paulo Rocco, 255 – Ilha do Fundão, CEP 21941-913 Rio de Janeiro, Brazil*

^b *Universidade Federal de Santa Catarina, R. Profa. Maria Flora Pausewang, s/n – Trindade, CEP 88036-800 Florianópolis, Santa Catarina, Brazil*

* Corresponding author.

E-mail address: edmarchiori@gmail.com (E. Marchiori).

Available online 25 July 2016

<http://dx.doi.org/10.1016/j.rppnen.2016.06.005>
2173-5115/

© 2016 Sociedade Portuguesa de Pneumologia. Published by Elsevier España, S.L.U. This is an open access article under the CC BY-NC-ND license (<http://creativecommons.org/licenses/by-nc-nd/4.0/>).