

PULMONOLOGY



www.journalpulmonology.org

## PHOTO

# Large cell neuroendocrine lung carcinoma – A challenging rare tumour



## J.C. Duarte<sup>a</sup>, S. Ferreira<sup>a</sup>, M. Valério<sup>a</sup>, H. Garcia<sup>b</sup>, C. Lousada<sup>a</sup>

<sup>a</sup> Serviço de Pneumologia do Centro Hospitalar do Médio Tejo, Torres Novas, Portugal <sup>b</sup> Laboratório de Anatomia Patológica CEDAP, Coimbra, Portugal

Received 7 June 2022; accepted 9 June 2022 Available online 16 September 2022

A 56-year-old white male presented with a voluminous right supraclavicular node with 2 months of evolution. He was a railroad worker, a heavy smoker and with no past medical history. The physical examination revealed a voluminous palpable, non-movable, right supraclavicular node. A cervical and thoracic CT scan was performed and revealed a voluminous heterogeneous right laterocervical mass, measuring  $94 \times 65$  mm in greater diameter, involving the ipsilateral internal jugular vein and associated with multiple mediastinal and hilar nodes (Fig. 1 - A and B). He underwent an incisional biopsy of this right supraclavicular mass and pathology result was compatible with a large cell neuroendocrine carcinoma (LCNEC) of the lung. Immunohistochemistry was positive for neuroendocrine markers, including chromogranin A, synaptophysin (Fig. 1 - C), CD56 and Ki67, and for thyroid transcription factor-1 (TTF-1) (Fig. 1 - D). The Ki67 index was >90%. There was also evidence of right adrenal gland and multiple brain metastases. He underwent radiation therapy on the right supraclavicular mass and cranial. Following worsening of his general and neurological condition, the patient died and it was not possible to start his cytostatic treatment.

The authors report a patient with a LCNEC of the lung with an atypical presentation and no pulmonary findings on the CT scan and also with no respiratory complaints but where biopsy was fundamental to obtaining the correct histopathological diagnosis. The authors also highlight two specific and uncommon features present in these case: the majority of mediastinal LCNEC originate from the thymus<sup>1</sup> and pulmonary LCNEC are less likely to present with advanced stage disease.<sup>2</sup>

## **Conflicts of interest**

The authors have no conflicts of interest on the manuscript subject.

https://doi.org/10.1016/j.pulmoe.2022.06.013

2531-0437/© 2022 Sociedade Portuguesa de Pneumologia. Published by Elsevier España, S.L.U. This is an open access article under the CC BY-NC-ND license (http://creativecommons.org/licenses/by-nc-nd/4.0/).

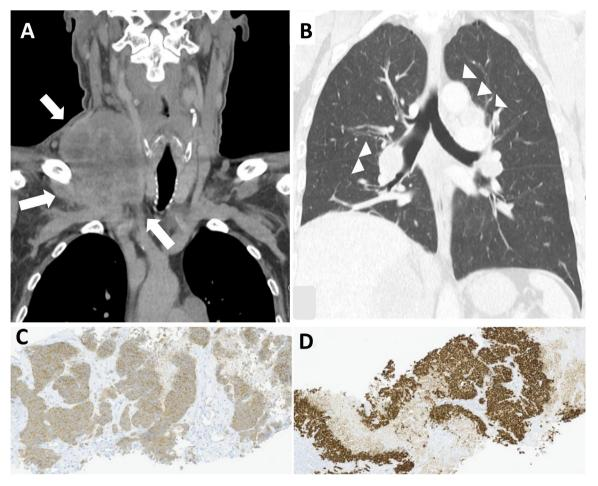

**Fig. 1** Cervical (A) CT scan revealed a voluminous heterogeneous right laterocervical mass, involving the ipsilateral internal jugular vein (white arrows). Thoracic (B) CT scan revealing multiple mediastinal and hilar nodes (white arrowheads) with no pulmonary findings. Immunohistochemistry from biopsy of the right supraclavicular mass whose pathology result was compatible with a large cell neuroendocrine carcinoma of the lung: positivity for neuroendocrine markers, including synaptophysin (C) and for thyroid transcription factor-1 (TTF-1) (D).

#### References

 Hidaka T, Okuzumi S, Matsuhashi A, Takahashi H, Hata K, Shimizu S, et al. Large cell neuroendocrine carcinoma of the mediastinum successfully treated with systemic chemotherapy after palliative radiotherapy. Intern Med. 2019;58(4):563-8. https://doi.org/10.2169/internalmedicine.0437-17.

 Corbett V, Arnold S, Anthony L, Chauhan A. Management of large cell neuroendocrine carcinoma. Front Oncol. 2021;11:653162. https://doi.org/10.3389/fonc.2021.653162.